



Clinical remission of feline sino-nasal aspergillosis despite evidence of persistent infection

Authors: Fawsitt, Jack, Russell, Oliver, Alexander, Akash, Peschard, Anne-Lorraine, Wong, Hannah, et al.

Source: Journal of Feline Medicine and Surgery Open Reports, 9(2)

Published By: SAGE Publishing

URL: <https://doi.org/10.1177/20551169231201605>

BioOne Complete (complete.BioOne.org) is a full-text database of 200 subscribed and open-access titles in the biological, ecological, and environmental sciences published by nonprofit societies, associations, museums, institutions, and presses.

Your use of this PDF, the BioOne Complete website, and all posted and associated content indicates your acceptance of BioOne's Terms of Use, available at www.bioone.org/terms-of-use.

Usage of BioOne Complete content is strictly limited to personal, educational, and non - commercial use. Commercial inquiries or rights and permissions requests should be directed to the individual publisher as copyright holder.

BioOne sees sustainable scholarly publishing as an inherently collaborative enterprise connecting authors, nonprofit publishers, academic institutions, research libraries, and research funders in the common goal of maximizing access to critical research.



Clinical remission of feline sino-nasal aspergillosis despite evidence of persistent infection

Jack Fawsitt , Oliver Russell , Akash Alexander, Anne-Lorraine Peschard, Hannah Wong and Andre Kortum

Journal of Feline Medicine and Surgery Open Reports
1–6

© The Author(s) 2023

Article reuse guidelines:

sagepub.com/journals-permissions

DOI: 10.1177/20551169231201605

journals.sagepub.com/home/jfmsopenreports

This paper was handled and processed by the European Editorial Office (ISFM) for publication in *JFMS Open Reports*



Abstract

Case summary Feline sino-nasal aspergillosis is a rare condition with only sparse heterogeneous reports in the literature regarding its treatment. This report describes the presentation, treatment and outcome of a cat with sino-nasal aspergillosis treated by meticulous debridement in combination with topical and systemic azole therapy. Diagnosis was based on MRI, in combination with rhinoscopic assessment and visualisation of fungal plaques, followed by histopathology, fungal culture and panfungal PCR. The cat was treated by debridement of fungal plaques via anterior rhinoscopy and frontal sinusotomy and local instillation of 1% clotrimazole solution, followed by a 4-week course of oral itraconazole. Histopathology confirmed fungal rhinitis and culture identified *Aspergillus fumigatus* and *Aspergillus versicolor*. Clinical remission was achieved after treatment; however, evidence of persistent infection was confirmed in the post-mortem examination 8 months after the cat was euthanased for unrelated reasons.

Relevance and novel information Despite clinical remission, the persistence of fungal infection post mortem highlights the challenges of monitoring the response to treatment and illustrates that the resolution of clinical signs does not necessarily equate with a disease cure.

Keywords: Sino-nasal aspergillosis; clinical remission; multimodal therapy; *Aspergillus versicolor*; *Aspergillus fumigatus*

Accepted: 30 August 2023

Introduction

Sino-nasal aspergillosis (SNA) is a rare condition in cats, typically characterised by sneezing, nasal discharge and nasal turbinate destruction.¹ It is distinguished from the more invasive sino-orbital aspergillosis (SOA) by the lack of orbital and surrounding tissue invasion; however, it has been suggested that SOA may represent an extension of SNA caused by the more invasive *Aspergillus* species.^{2,3} Owing to its rarity, the evidence base regarding feline SNA is limited compared with the canine and human literature.⁴ Furthermore, previous guidelines on the treatment of feline SNA are often conflicting, some stating that systemic antifungal agents are required in combination with local therapy,⁵ and others stating that systemic therapy is only required if there is histological

evidence of mucosal invasion by fungal hyphae or culture of *Aspergillus felis*.^{4,6,7}

This case report describes the treatment and outcome of a rare condition of feline SNA resulting from *Aspergillus versicolor* and *Aspergillus fumigatus* coinfection. Treatment involved debridement in combination with topical and systemic azole therapy with repeat

The Queen's Veterinary School Hospital Cambridge University Veterinary School, Cambridge, UK

Corresponding author:

Jack Fawsitt BSc (Hons), BVetMed, MRCVS, The Queen's Veterinary School Hospital Cambridge University Veterinary School, Madingley Road, Cambridge, CB3 0ES, UK
Email: Jackfawsitt93@gmail.com



Creative Commons CC BY: This article is distributed under the terms of the Creative Commons Attribution 4.0 License (<https://creativecommons.org/licenses/by/4.0/>) which permits any use, reproduction and distribution of the work without further permission provided the original work is attributed as specified on the SAGE and Open Access pages (<https://us.sagepub.com/en-us/nam/open-access-at-sage>).

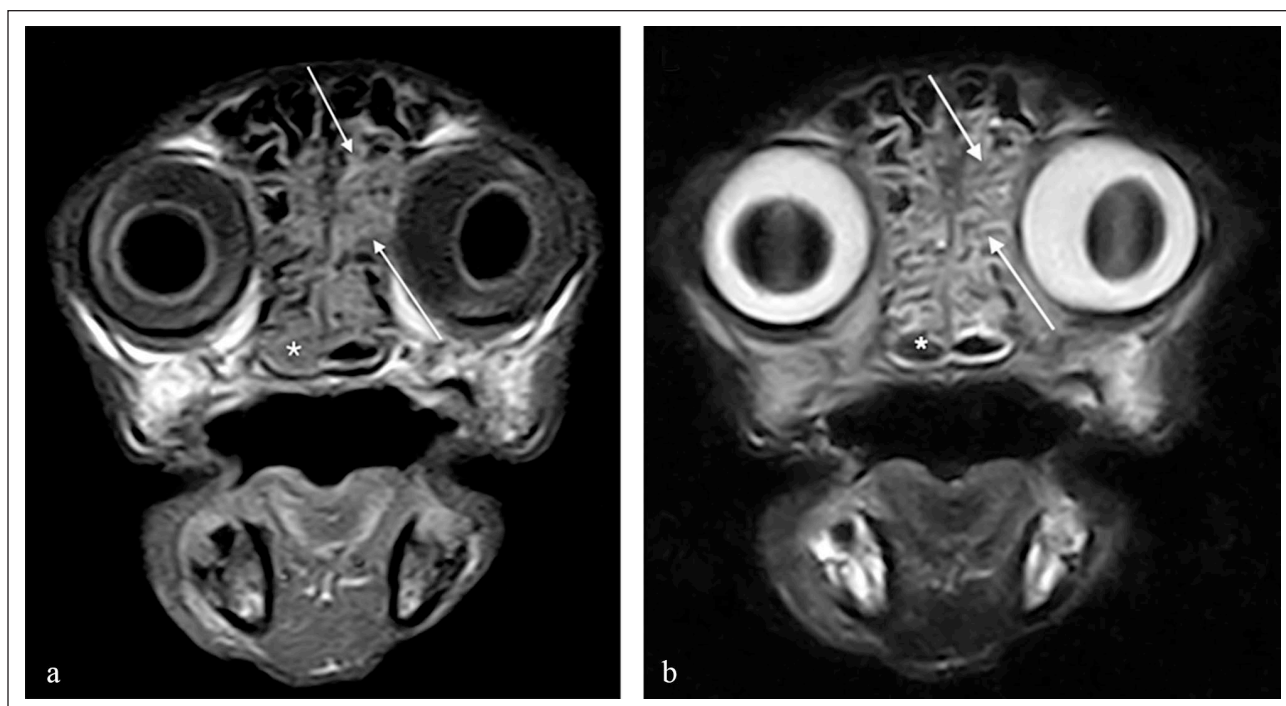

Figure 1 Transverse MRI scans at the level of the caudal nasal turbinates. (a) A T1-weighted image is provided as well as (b) a T2-weighted image. Material is visible between the turbinates (arrows) and in the right choana (asterisk) in the normally gas-filled (signal void) space

MRI. Since this is a rare condition with no previous reports of feline SNA from *A versicolor*, this case report aims to contribute clinically relevant data to the current limited literature.

Case description

A male neutered domestic shorthair cat aged 13 years and 10 months was presented with a 5-day history of intermittent epistaxis. Lateralisation of epistaxis could not be determined owing to paroxysms of sneezing. The patient had been investigated 19 months previously for sneezing, bilateral purulent nasal discharge and intermittent epistaxis. Investigations, including MRI (Figure 1), rhinoscopy and nasal histopathology, had been consistent with chronic lymphoplasmacytic and neutrophilic rhinitis. Ulceration of the nasal planum, gingivostomatitis and glossitis had been documented and a positive feline calicivirus result obtained on PCR. After a full-mouth dental extraction, the oral lesions resolved and nasal signs were reported to have improved. Aside from a longstanding history of concurrent diabetes mellitus (well managed with lente insulin 3.0IU SC q12h, Caninsulin; MSD Animal Health), there was no other pertinent medical history, including no travel outside of the UK.

The clinical examination was unremarkable, with no evidence of nasal discharge, deformity, altered airflow and no pain on nasal and facial palpation. Clinicopathological

investigations identified no abnormalities other than a mild mature neutrophilia ($19.03 \times 10^9/l$, reference interval [RI] $2.5\text{--}12.5 \times 10^9/l$) and moderate, regenerative anaemia (PCV 20%, RI 26–45; reticulocytes $260 \times 10^9/l$, RI $0\text{--}60 \times 10^9/l$). MRI of the head documented multifocal turbinate destruction with T2-weighted (T2W) hyperintense material throughout both nasal cavities, extending into the right frontal sinus and the left sphenoid sinus (Figure 2). The right frontal sinus was filled with heterogeneously T2W hypointense, T1-weighted mildly hyperintense non-contrast enhancing material. Similar material was also present in the right ventral meatus and choana.

On rhinoscopy, turbinate destruction was evident bilaterally, along with a large volume of mucopurulent discharge. In both middle meatuses, conglomerates of cream-brown caseous material resembling fungal plaques extended into the caudal ventral meatus in the right nasal cavity and occluded the choana. The plaques were debrided and retrieved via the external nares and via the choanae into the nasopharynx. Both nasal cavities were flushed copiously with 0.9% sodium chloride. Histopathology of the nasal turbinates and plaques demonstrated a marked chronic-active ulcerative neutrophilic sinusitis with abundant intraluminal periodic acid–Schiff (PAS)-positive fungal hyphae, consistent with fungal rhinosinusitis; however, the fungal culture and PCR were negative.

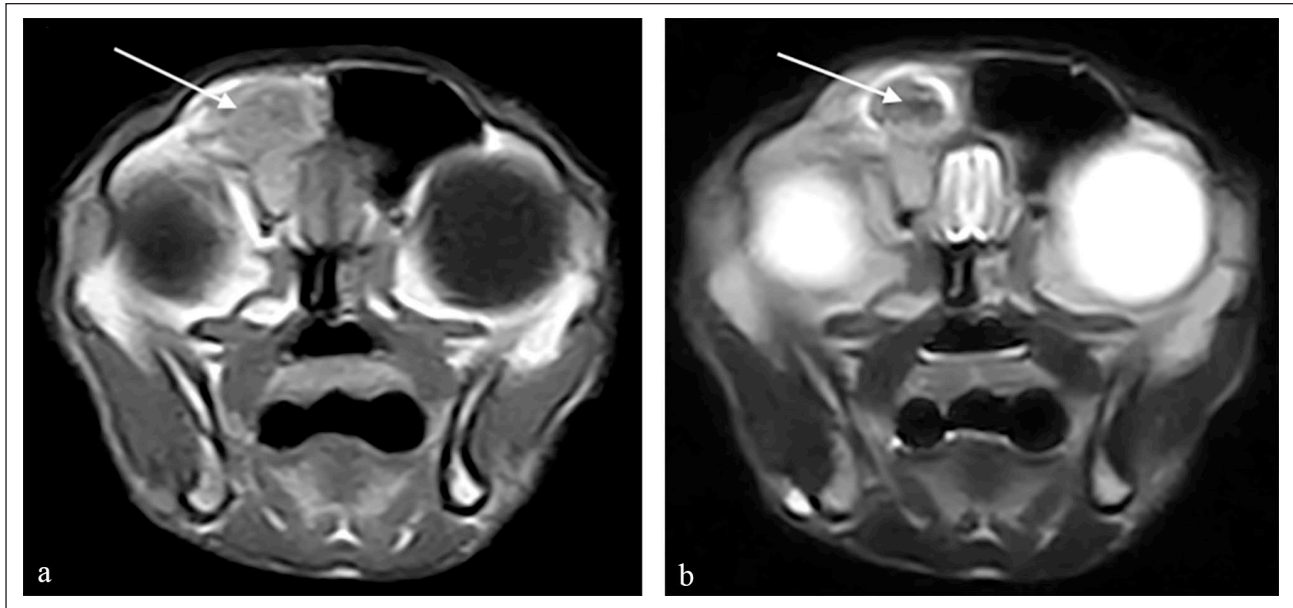

Figure 2 Transverse MRI scans at the level of the caudal nasal turbinates. (a) A T1-weighted (T1W) image is provided as well as (b) a T2-weighted (T2W) image. The right frontal sinus is filled with heterogeneously T2W hypointense, T1W mildly hyperintense non-contrast enhancing material (arrow).

Given the evidence of frontal sinus involvement on imaging, a bilateral sinusotomy was subsequently performed. A large volume of material resembling fungal plaques filled the right frontal sinus with a smaller amount of white discharge in the left sinus. This material was debrided and both sinuses were lavaged with 0.9% sodium chloride. The nasopharynx and external nares were then occluded before instilling a liquid solution of 1% clotrimazole (Canesten; Bayer) into the frontal sinus via the sinusotomy site until the nasal cavity and frontal sinus were filled. After a dwell time of 15 mins, the solution was drained via the external nares, followed by routine closure of the sinusotomy sites. The patient recovered uneventfully and was discharged with a 4-week course of itraconazole (5 mg/kg q24h PO, Itrafungol; Elanco).

On reassessment after 1 month, the cat was considered to have complete resolution of clinical signs. Clinical examination was unremarkable with no evidence of nasal discharge, no disrupted nasal airflow or pain or deformity of the nasal, maxillary or frontal bones. Repeat imaging was discussed but was declined due to the cat's clinical improvement. Itraconazole medication was discontinued, and the patient remained free of clinical signs for 8 months before re-presenting to the hospital for a 1-week history of hyporexia, lethargy, abdominal distension and a 3–4-month history of weight loss. Clinical investigations were consistent with a metastatic pancreatic adenocarcinoma and the patient was subsequently humanely euthanased. A post-mortem MRI head scan documented material within the nasal cavity, left frontal sinus, sphenoidal sinus and ventral

aspect of the nasopharynx, consistent with the previous fungal rhinosinusitis (Figure 3). On necropsy, the pancreatic mass was diagnosed as a pancreatic ductal adenocarcinoma. Large fungal plaques were also identified between the left and right ethmoturbinates and both frontal sinuses were filled with firm cream tissue. The right frontal sinus contained large amounts of gelatinous fluid. Histopathology confirmed large numbers of luminal PAS-positive fungal hyphae alongside degenerate neutrophils and proteinaceous debris (Figures 4 and 5). The panfungal PCR was negative due to unidentified inhibitory factors; however, culture identified two *Aspergillus* species, *A fumigatus* and *A versicolor*.

Discussion

Previous reports on the management of feline SNA describe the use of systemic antifungals, topical application of azole agents and debridement either in isolation or in combination;^{4–6,8,9} however, given the limited numbers of cats reported and the variability in treatment regimens, conclusions regarding treatment efficacy are difficult to draw. In this case with *A versicolor* and *A fumigatus* co-infection, the clinical presentation, imaging findings and histological changes were similar to previously reported feline SNA cases. Complete clinical remission was achieved after endoscopic and surgical debridement, topical instillation of clotrimazole and oral itraconazole therapy; however, the post-mortem findings demonstrate that clinical signs may correlate poorly with disease status and clinical remission cannot be relied upon as an indicator of disease cure.

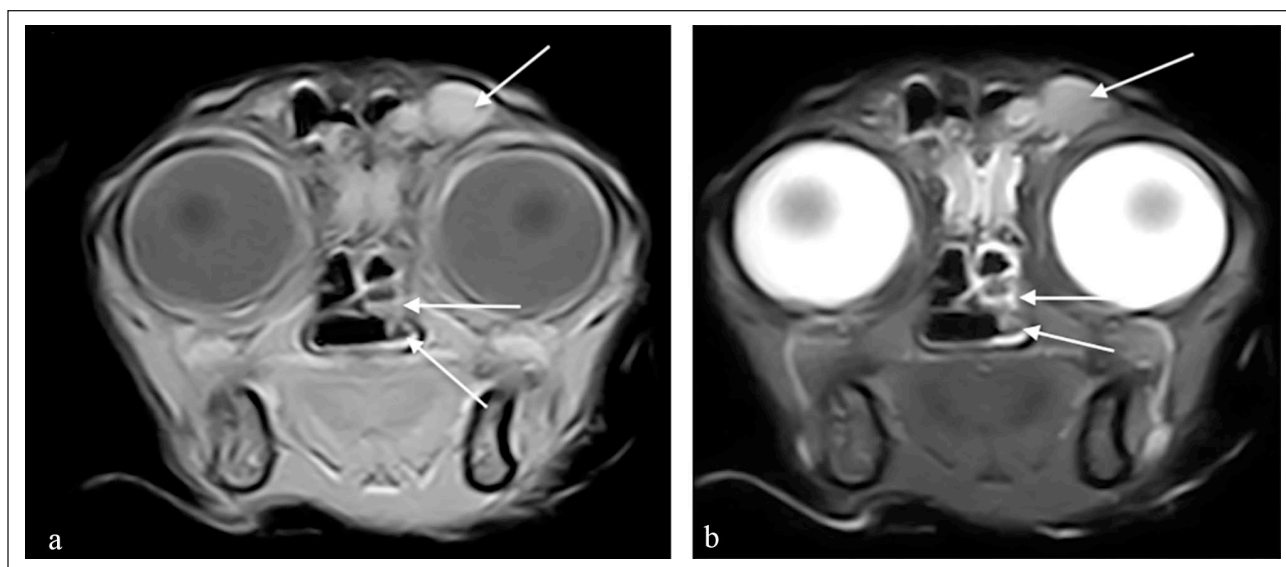

Figure 3 Transverse MRI scans at the level of the caudal nasal turbinates. (a) A T1-weighted (T1W) image is provided as well as (b) a T2-weighted (T2W) image. T2W and T1W hyperintense material fills the left frontal sinus (top arrow), left sphenoidal sinus (middle arrow) and the ventral left aspect of the nasopharynx (bottom arrow).

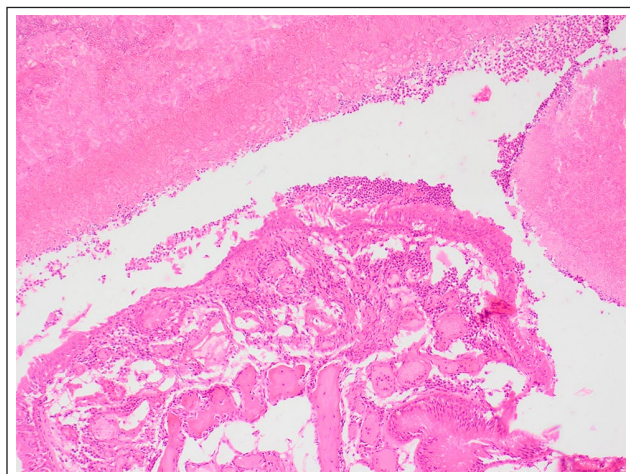

Figure 4 $\times 100$ magnification haematoxylin and eosin staining of post-mortem nasal biopsy with degenerate neutrophils and proteinaceous debris

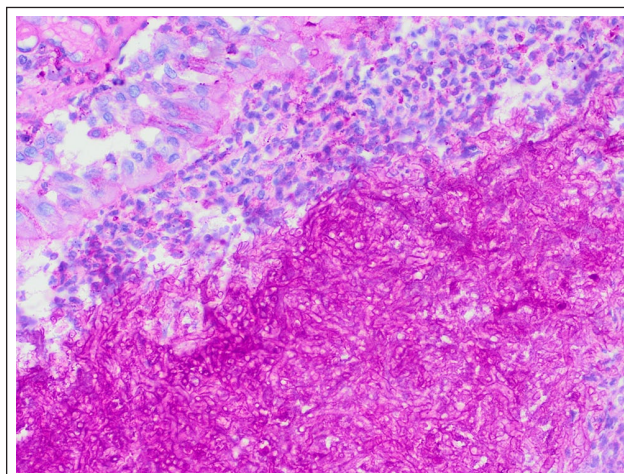

Figure 5 $\times 400$ magnification of post-mortem nasal biopsy with PAS (periodic acid-Schiff) staining with PAS-positive fungal hyphae.

The role of fungal plaque debridement is currently controversial. In humans, treatment of fungus balls or aspergillomas – a non-invasive fungal rhinosinusitis resembling feline and canine SNA – is managed by endoscopic or surgical debridement alone, without adjunctive topical or systemic therapy.^{10–12} Debridement is considered to be an important part of treatment in both dogs and cats; however, the evidence base to support this supposition is currently limited.^{4,6,8,9,13,14} Treatment in dogs typically involves a combination of fungal plaque debridement and topical azole therapy either by passage of nasal catheters or by frontal sinus trephination, with reported cure rates in the range of 62–94%.^{13–16}

In cats, while there are reports of successful clotrimazole infusion without debridement,^{17,18} more recent literature suggests debridement is essential.^{4,6} However, in a previous case report of *A fumigatus* rhinosinusitis in a British Shorthair treated with endoscopic debridement and oral itraconazole, relapse occurred after 4.5 months, necessitating repeat debridement and further oral therapy.⁸ While the reasons for recurrence are poorly understood, this may be partly related to the smaller size of the feline skull; complete debridement is more difficult to achieve endoscopically, particularly if the disease involves the caudal nasal cavity or paranasal sinuses. Consequently, it is plausible that adjunctive treatment with topical

antifungal agents could offer a therapeutic advantage by targeting residual fungal disease. The ideal infusion dwell time in cats is currently not known, with a reported range, across both canine and feline patients, of 5 mins to 1 h.^{4,6,15,18–20} A shorter dwell time of 15 mins was chosen with due consideration to the accumulative general anaesthetic time of previous procedures; 15 mins was based on the shorter times reported in canine patients.¹⁵

Although anterograde endoscopic examination and debridement of the frontal sinuses is described in dogs, this approach is not feasible in cats owing to the narrow aperture of the naso-frontal ostium and the density and vascularity of the ethmoid turbinates.²¹ However, in light of the imaging in this case, evaluation of the frontal sinuses was considered important and sinusotomy was performed to facilitate exploration, debridement and topical administration of clotrimazole solution. Nonetheless, exploration and debridement of the caudal nasal cavity and ethmoid turbinates are practically challenging; it might be hypothesised that the persistence of fungal lesions or secretions in these areas were influential factors in the outcome of this case.

The need for systemic antifungal therapy is debated and, in the absence of a strong evidence base, recommendations are often conflicting and based on expert opinion. For example, while some guidelines on SNA state that systemic antifungals are required in combination with local therapy, others recommend their use only if there is histological evidence of mucosal invasion with fungal hyphae or culture of *A felis*.^{4,6,8} The reported clinical response in two cats with SOA using combined systemic antifungal therapy alone further supports the use of systemic antifungals, particularly when there is concern regarding invasive fungal species.³ Itraconazole was used in this case based on UK prescribing regulations and previous reports of its efficacy alongside debridement; however, the optimal antifungal agents and treatment duration are unknown. Likewise, the value of combination therapy compared with treatment with debridement or topical therapy alone, and the influence of the causative fungal species on treatment outcome require further study.

Evaluating the response to treatment is challenging as structural changes are likely to persist and many owners are reluctant to pursue repeat imaging, rhinoscopy and resampling due to the associated morbidity and financial considerations. For this reason, quantitative PCR on nasal swab samples has recently been evaluated for monitoring the treatment outcome in dogs with SNA, with a reported sensitivity of 70% and specificity of 96.2%.²² This has not been evaluated in cats and is likely to prove practically challenging in this species. In addition, as seen in this case, PCR may be falsely negative despite a positive culture due to various inhibitory factors unique to the fungus that substantially

reduce the amount of fungal DNA detected.^{23,24} Clinical signs are therefore often used as a surrogate to evaluate treatment efficacy; however, the persistence of fungal disease in this case suggests that the resolution of clinical signs cannot be relied upon as a reliable marker of disease cure. Further research is required to better define the outcomes of cats with fungal rhinitis and to determine the optimal means of evaluating treatment response.

Conclusions

The treatment of feline SNA by endoscopic and surgical debridement, in combination with topical instillation of 1% clotrimazole solution, and systemic itraconazole therapy, resulted in clinical remission of SNA in this case. However, post-mortem investigations confirmed persistent infection, indicating that clinical signs do not necessarily correlate with disease status and may be an unreliable indicator of treatment efficacy. Further studies are warranted to corroborate these findings, establish the optimal treatment regimen and means of evaluating treatment outcome, and determine if disease progression and treatment response differ according to the underlying fungal aetiology.

Acknowledgements The authors gratefully acknowledge Jane Ladlow for their involvement in the described case.

Conflict of interest The authors declared no potential conflicts of interest with respect to the research, authorship, and/or publication of this article.

Funding The authors received no financial support for the research, authorship, and/or publication of this article.

Ethical approval The work described in this manuscript involved the use of non-experimental (owned or unowned) animals. Established internationally recognised high standards ('best practice') of veterinary clinical care for the individual patient were always followed and/or this work involved the use of cadavers. Ethical approval from a committee was therefore not specifically required for publication in *JFMS Open Reports*. Although not required, where ethical approval was still obtained, it is stated in the manuscript.

Informed consent Informed consent (verbal or written) was obtained from the owner or legal custodian of all animal(s) described in this work (experimental or non-experimental animals, including cadavers) for all procedure(s) undertaken (prospective or retrospective studies). No animals or people are identifiable within this publication, and therefore additional informed consent for publication was not required.

ORCID iDs Jack Fawsitt  <https://orcid.org/0009-0008-0049-4852>

Oliver Russell  <https://orcid.org/0009-0003-0205-4678>

Hannah Wong  <https://orcid.org/0000-0002-9530-7106>

References

- 1 Barrs VR. **Aspergillosis-feline.** In: Ettinger SJ, Feldman E and Côté E (eds). *Textbook of veterinary internal medicine: diseases of the dog and the cat.* St Louis, MO: Elsevier, 2017, pp 1039–1044.
- 2 Giordano C, Gianella P, Bo S, et al. **Invasive mould infections of the naso-orbital region of cats: a case involving *Aspergillus fumigatus* and an aetiological review.** *J Feline Med Surg* 2010; 12: 714–723.
- 3 Kay A, Boland L, Kidd SE, et al. **Complete clinical response to combined antifungal therapy in two cats with invasive fungal rhinosinusitis caused by cryptic *Aspergillus* species in section *Fumigati*.** *Med Mycol Case Rep* 2021; 34: 13–17.
- 4 Barrs VR and Talbot JJ. **Feline aspergillosis.** *Vet Clin North Am Small Anim Pract* 2014; 44: 51–73.
- 5 Hartmann K, Lloret A, Pennisi MG, et al. **Aspergillosis in cats: ABCD guidelines on prevention and management.** *J Feline Med Surg* 2013; 15: 605–610.
- 6 Barrs VR and Talbot JJ. **Fungal rhinosinusitis and disseminated invasive aspergillosis in cats.** *Vet Clin North Am Small Anim Pract* 2020; 50: 331–357.
- 7 Barrs VR, Beatty JA, Dhand NK, et al. **Computed tomographic features of feline sino-nasal and sino-orbital aspergillosis.** *Vet J* 2014; 201: 215–222.
- 8 Tamborini A, Robertson E, Talbot JJ, et al. **Sinonasal aspergillosis in a British Shorthair cat in the UK.** *JFMS Open Rep* 2016; 2. DOI: 10.1177/2055116916653775.
- 9 Barrs VR, Halliday C, Martin P, et al. **Sinonasal and sino-orbital aspergillosis in 23 cats: aetiology, clinicopathological features and treatment outcomes.** *Vet J* 2012; 191: 58–64.
- 10 Uri N, Cohen-Kerem R, Elmalah I, et al. **Classification of fungal sinusitis in immunocompetent patients.** *Otolaryngol Head Neck Surg* 2003; 129: 372–378.
- 11 Montone KT. **Pathology of fungal rhinosinusitis: a review.** *Head Neck Pathol* 2016; 10: 40–46.
- 12 Deutsch PG, Whittaker J and Prasad S. **Invasive and non-invasive fungal rhinosinusitis – a review and update of the evidence.** *Medicina (B Aires)* 2019; 55. DOI: 10.3390/medicina55070319.
- 13 Hazuchova K, Neiger R and Stengel C. **Topical treatment of mycotic rhinitis-rhinosinusitis in dogs with meticulous debridement and 1% clotrimazole cream: 64 cases (2007–2014).** *J Am Vet Med Assoc* 2017; 250: 309–315.
- 14 Zonderland JL, Störk CK, Saunders JH, et al. **Intranasal infusion of enilconazole for treatment of sinonasal aspergillosis in dogs.** *J Am Vet Med Assoc* 2002; 221: 1421–1425.
- 15 Sissener TR, Bacon NJ, Friend E, et al. **Combined clotrimazole irrigation and depot therapy for canine nasal aspergillosis.** *J Small Anim Pract* 2006; 47: 312–315.
- 16 Sharp NJH, Sullivan M, Harvey CE, et al. **Treatment of canine nasal aspergillosis with enilconazole.** *J Vet Intern Med* 1993; 7: 40–43.
- 17 Tomsa K, Glaus TM, Zimmer C, et al. **Fungal rhinitis and sinusitis in three cats.** *J Am Vet Med Assoc* 2003; 222: 1380–1384.
- 18 Furrow E and Groman RP. **Intranasal infusion of clotrimazole for the treatment of nasal aspergillosis in two cats.** *J Am Vet Med Assoc* 2009; 235: 1188–1193.
- 19 Stanton JA, Miller ML, Johnson P, et al. **Treatment of canine sinonasal aspergillosis with clotrimazole infusion in patients with cribriform plate lysis.** *J Small Anim Pract* 2018; 59: 411–414.
- 20 Mathews KG, Davidson AP, Koblik PD, et al. **Comparison of topical administration of clotrimazole through surgically placed versus nonsurgically placed catheters for treatment of nasal aspergillosis in dogs: 60 cases (1990–1996).** *J Am Vet Med Assoc* 1998; 213: 501–506.
- 21 Ballber C, Hill TL and Bommer NX. **Minimally invasive treatment of sino-nasal aspergillosis in dogs.** *J Vet Intern Med* 2018; 32: 2069–2073.
- 22 Biénès T, Vangrinsven E, Fastrès A, et al. **Utility of fungal polymerase chain reaction on nasal swab samples in the diagnosis and monitoring of sinonasal aspergillosis in dogs.** *J Vet Intern Med* 2022; 36: 1295–1302.
- 23 Khot PD and Fredricks DN. **PCR-based diagnosis of human fungal infections.** *Expert Rev Anti Infect Ther* 2009; 7: 1201–1221.
- 24 Van Burik JA, Myerson D, Schreckhise RW, et al. **Panfungal PCR assay for detection of fungal infection in human blood specimens.** *J Clin Microbiol* 1998; 36: 1169–1175.